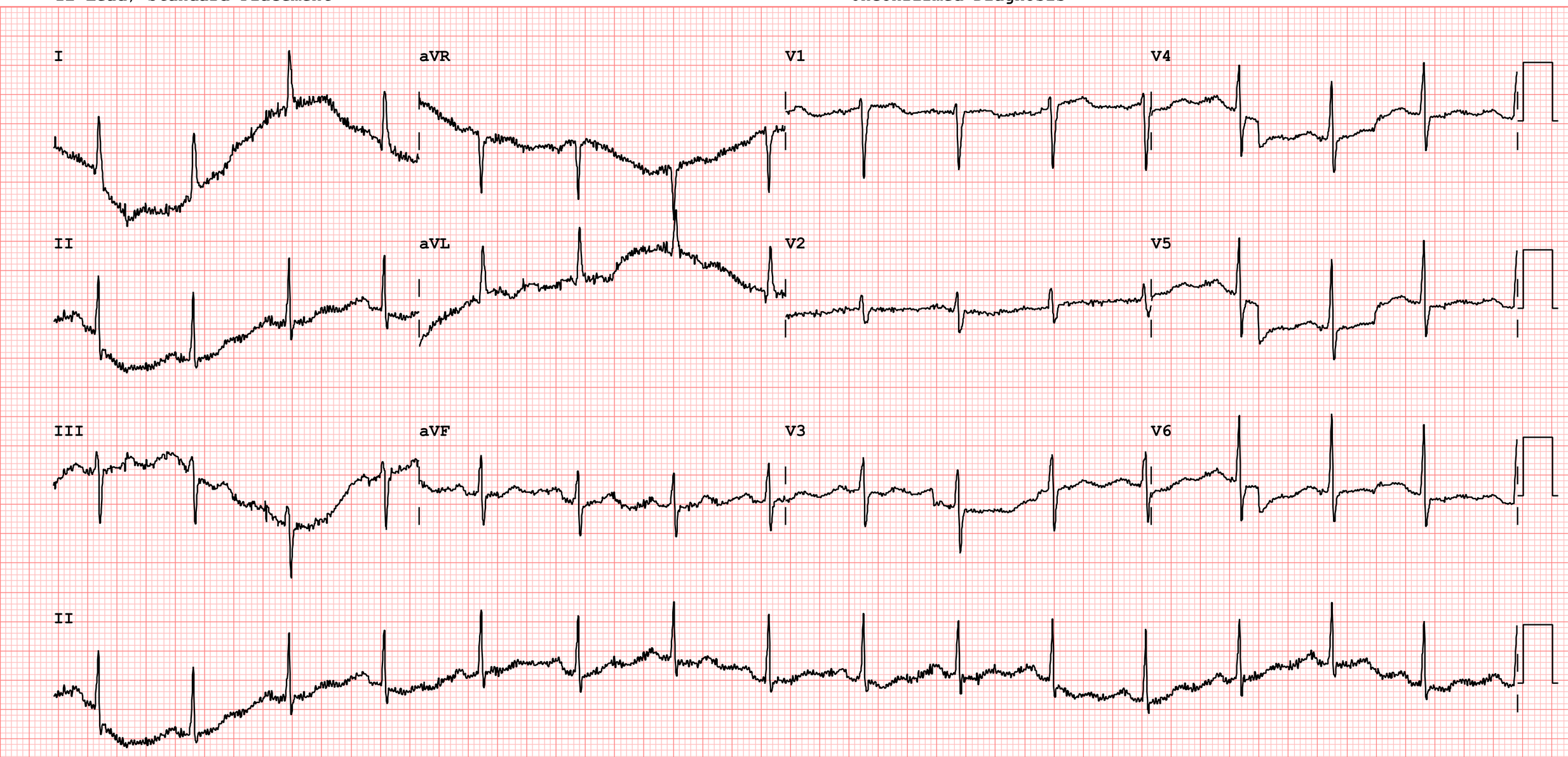
THOUTAM CHENDRAKALA 19/07/2021 10:51:50

76 Years Female SRINIVASA HEART CENTRE,HNK,WGL.

Rate	93	. SINUS RHYTHM.....normal P axis, V-rate 50- 99
RR	645	. LOW VOLTAGE, PRECORDIAL LEADS.....precordial leads <1.0mV
PR	152	. BORDERLINE REPOLARIZATION ABNORMALITY.....ST dep & abnormal T
QRSD	108	. PROLONGED QT INTERVAL.....QTc >500mS
QT	427	. BASELINE WANDER IN LEAD(S) I,II,III,aVR,aVL,V1
QTcB	532	
QTcF	494	
--AXIS--		
P	76	
QRS	14	
T	139	

- ABNORMAL ECG -

12 Lead; Standard Placement Unconfirmed Diagnosis



Device: Speed: 25 mm/sec Limb: 10 mm/mV Chest: 10.0 mm/mV F 60~ 0.15-150 Hz 100B CL P?